# Ikimon Coloring ~ Kidney ~



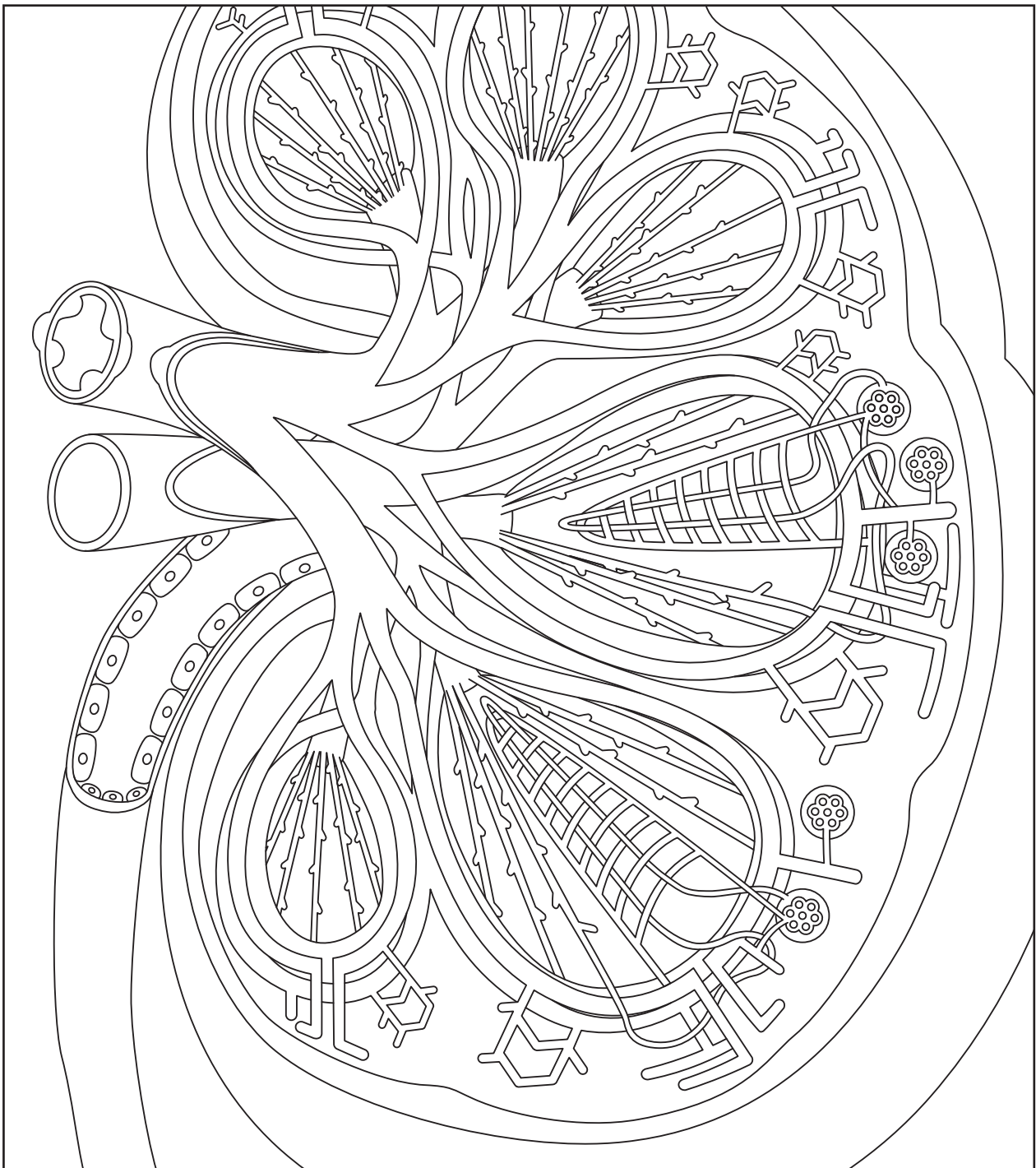

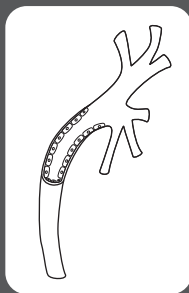

Ureter



Renal tubules



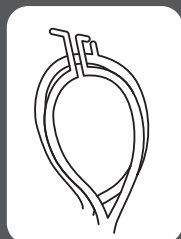

Arcuate artery  
and arcuate vein



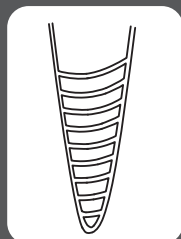

Medullary  
capillary  
plexus



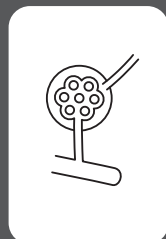

Renal  
corpuscle



Bowman's capsule



Glomerulus